



### **Ehlers-Danlos Syndrome**

## **Precision Panel**



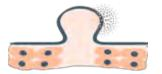

#### Overview

Ehlers-Danlos Syndromes (EDS) are a clinically and genetically heterogeneous group of connective-tissue disorders, where the genetic defect affects collagen and connective-tissue synthesis and structure. It is characterized by hypermobility, cutaneous fragility and hyperextensibility. Since the connective tissue is the tissue that helps body growth as well as serving as a scaffold for cells and organs, Ehlers-Danlos is a pleiotropic syndrome affecting the skin, joints and blood vessels. It has been classically divided into six types (classical, hypermobile, vascular, kyphoscoliotic, arthrochalasis and dermatosparaxis), where the underlying collagen abnormality is different for each type. In some cases, EDS can be life threatening, whereas in others, individuals live a relatively uneventful life. EDS can have phenotypic overlap with conditions such as Marfan disease and cutis laxa.

The Igenomix Ehlers-Danlos Syndrome Precision Panel can be used to make an accurate and directed diagnosis as well as a differential diagnosis of connective tissue disorders due to their overlapping phenotypic features ultimately leading to a better management and prognosis of the disease. It provides a comprehensive analysis of the genes involved in this disease using next-generation sequencing (NGS) to fully understand the spectrum of relevant genes involved.

#### Indications

The Igenomix Ehlers-Danlos Syndrome Precision Panel is indicated for those patients with a clinical suspicion or diagnosis of EDS presenting with:

- Skin hyperextensibility
- Joint Hypermobility
- Easy bruising
- Retinal detachment
- Mitral valve prolapse
- Hernias and organ prolapse
- Skeletal abnormalities: pectus excavatum, high arched palate, pes planus
- Digestive problems: heartburn and constipation
- Urinary stress incontinence





#### **Clinical Utility**

The clinical utility of this panel is:

- The genetic and molecular confirmation for an accurate clinical diagnosis of a symptomatic patient. Clinical overlap exists between different EDS subtypes, as well as with other heritable connective tissue disorders, therefore the diagnosis relies on molecular confirmation with genetic identification of causative genes.
- Early initiation of treatment with a multidisciplinary team in the form of physical therapy and surveillance to prevent vascular complications.
- Risk assessment and genetic counselling of asymptomatic family members according to the mode of inheritance.
- Improvement of delineation of genotype-phenotype correlation.

## Genes & Diseases

| GENE     | OMIM DISEASES   | INHERITANCE* | % GENE<br>COVERAGE<br>(20X) | HGMD**        |
|----------|---|--------------|-----------------------------|---------------|
| ABCC6    | Generalized Arterial Calcification Of Infancy, Pseudoxanthoma Elasticum   | AD,AR        | 99                          | 346 of<br>349 |
| ABL1     | Congenital Heart Defects And Skeletal Malformations Syndrome  | AD           | 99.93                       | 8 of 8        |
| ACTA2    | Familial Thoracic Aortic Aneurysm, Moyamoya Disease, Multisystemic<br>Smooth Muscle Dysfunction Syndrome, Familial Thoracic Aortic Aneurysm<br>And Aortic Dissection  | AD           | 100                         | 88 of 88      |
| ADAMTS2  | Autosomal Recessive Ehlers-Danlos Syndrome Type VII, Dermatosparaxis<br>Ehlers-Danlos Syndrome  | AR           | 95.99                       | 9 of 10       |
| ADAMTSL2 | Geleophysic Dysplasia   | AR           | 49.32                       | 18 of 30      |
| AEBP1    | Classic-Like Ehlers-Danlos Syndrome Type 2<br>Autosomal Dominant Cutis Laxa, Corneal Clouding Cutis Laxa And Mental   | AR           | 99.35                       | 9 of 9        |
| ALDH18A1 | Retardation, Autosomal Dominant Spastic Paraplegia, Aldh18a1-Related<br>De Barsy Syndrome   | AD,AR        | 100                         | 39 of 40      |
| ATP6AP1  | Immunodeficiency  | X,XR,G       | 99.2                        | NA of NA      |
| ATP6V0A2 | Autosomal Recessive Cutis Laxa Type II, Wrinkly Skin Syndrome   | AR           | 99.99                       | 55 of 55      |
| ATP6V1A  | Autosomal Recessive Cutis Laxa Type IId, Undetermined Early-Onset<br>Epileptic Encephalopathy   | AD,AR        | 99.98                       | 9 of 9        |
| ATP6V1E1 | Autosomal Recessive Cutis Laxa, Type IIc  | AR           | 100                         | 2 of 2        |
| ΑΤΡ7Α    | Cutis Laxa X-linked, Menkes Disease, Distal X-linked Spinal Muscular<br>Atrophy, Occipital Horn Syndrome  | X,XR,G       | 99.83                       | NA of NA      |
| B3GALT6  | Ehlers-Danlos Syndrome, Spondyloepimetaphyseal Dysplasia With Joint Laxity  | AR           | 65.09                       | 24 of 39      |
| B3GAT3   | Multiple Joint Dislocations, Short Stature, Craniofacial Dysmorphism, With<br>Or Without Congenital Heart Defects   | AR           | 99.86                       | 15 of 15      |
| B4GALT7  | Ehlers-Danlos Syndrome Spondylodysplastic Type 1, B4galt7-Related<br>Spondylodysplastic Ehlers-Danlos Syndrome  | AR           | 99.92                       | 11 of 11      |
| BGN      | Meester-Loeys Syndrome, X-linked Spondyloepimetaphyseal Dysplasia   | X,XR,G       | 99.87                       | NA of NA      |
| C1R      | Periodontal Ehlers-Danlos Syndrome  | AD           | 98.89                       | 16 of 16      |
| C1S      | Periodontal Ehlers-Danlos Syndrome  | AD           | 100                         | 12 of 12      |
| CBS      | Homocystinuria Due To Cystathionine Beta-Synthase Deficiency, Classic<br>Homocystinuria   | AR           | 99.98                       | 192 of<br>194 |
| CHST14   | Ehlers-Danlos Syndrome, Musculocontractural Type, Musculocontractural Ehlers-Danlos Syndrome  | AR           | 97.7                        | 21 of 22      |
| CHST3    | Multiple Joint Dislocations, Short Stature, Craniofacial Dysmorphism, With<br>Or Without Congenital Heart Defects, Spondyloepiphyseal Dysplasia With<br>Congenital Joint Dislocations, Chst3-Related Skeletal Dysplasia | AR           | 99.97                       | 38 of 38      |
| COL11A1  | Fibrochondrogenesis, Marshall Syndrome, Stickler Syndrome Type II   | AD,AR        | 100                         | 104 of<br>106 |
| COL12A1  | Bethlem Myopathy, Ullrich Congenital Muscular Dystrophy, Myopathic<br>Ehlers-Danlos Syndrome  | AD           | 99.97                       | 18 of 19      |





|                   | Caffey Disease, Ehlers-Danlos Syndrome Type VII, Osteogenesis   |           |                | 1156 of            |
|-------------------|---|-----------|----------------|--------------------|
| COL1A1            | Imperfecta, Arthrochalasia Ehlers-Danlos Syndrome, Classical Ehlers-  | AD        | 99.98          | 1159               |
|                   | danlos Syndrome, Dermatofibrosarcoma Protuberans<br>Ehlers-Danlos Syndrome Arthrochalasia Type 2, Ehlers-Danlos Syndrome  |           |                | 576 of             |
| COL1A2            | Cardiac Valvular Form, Osteogenesis Imperfecta  | AD,AR     | 100            | 581                |
| COL2A1            | Achondrogenesis Type II, Czech Dysplasia, Epiphyseal Dysplasia, Multiple,<br>With Myopia And Conductive Deafness, Kniest Dysplasia, Osteoarthritis<br>With Mild Chondrodysplasia, Platyspondylic Lethal Skeletal Dysplasia<br>Spondyloepimetaphyseal Dysplasia, Stickler Syndrome, Autosomal<br>Dominant Otospondylomegaepiphyseal Dysplasia,<br>Dysspondyloenchondromatosis, Multiple Epiphyseal Dysplasia | AD,MU     | 100            | 583 of<br>583      |
| COL3A1            | Ehlers-Danlos Syndrome Type IV, Polymicrogyria With Or Without<br>Vascular-Type Ehlers-Danlos Syndrome, Vascular Ehlers-Danlos Syndrome   | AD,AR     | 100            | 676 of<br>676      |
| COL5A1            | Ehlers-Danlos Syndrome Classic Type 2, Ehlers-Danlos Syndrome Type 1  | AD        | 99.08          | 191 of<br>195      |
| COL5A2            | Ehlers-Danlos Syndrome Classic Type 2   | AD        | 100            | 45 of 45           |
| COL6A1            | Bethlem Myopathy, Ullrich Congenital Muscular Dystrophy   | AD,AR     | 99.96          | 182 of             |
|                   |   |           |                | 186<br>223 of      |
| COL6A2            | Bethlem Myopathy, Ullrich Congenital Muscular Dystrophy   | AD,AR     | 100            | 225<br>232 of      |
| COL6A3            | Bethlem Myopathy, Dystonia, Ullrich Congenital Muscular Dystrophy   | AD,AR     | 99.63          | 232                |
| CRTAP             | Osteogenesis Imperfecta Type VII  | AR        | 99.98          | 29 of 30           |
| DCC               | Familial Horizontal Gaze Palsy With Progressive Scoliosis With Impaired<br>Intellectual Development, Familial Congenital Mirror Movements   | AD,AR     | 94             | 39 of 39           |
| DSE               | Musculocontractural Ehlers-Danlos Syndrome  | AR        | 99.94          | 3 of 3             |
| EFEMP2            | Autosomal Recessive Cutis Laxa Autosomal Recessive Type Ib  | AR        | 99.99          | 17 of 17           |
|                   | Autosomal Dominant Cutis Laxa, Supravalvular Aortic Stenosis, Williams-   |           |                |                    |
| ELN               | Beuren Syndrome, Familial Thoracic Aortic Aneurysm And Aortic   | AD        | 99.99          | 95 of 96           |
| FBLN5             | Dissection, Williams Syndrome<br>Autosomal Dominant Cutis Laxa, Autosomal Recessive Cutis Laxa Type 1   | AD,AR     | 97.43          | 23 of 23           |
| FBN1              | Marfan Lipodystrophy Syndrome, Marfan Syndrome, Mass Syndrome,<br>Stiff Skin Syndrome, Weill-Marchesani Syndrome, Familial Thoracic Aortic<br>Aneurysm And Aortic Dissection, Glaucoma-Ectopia Lentis-<br>Microspherophakia-Stiff Joints-Short Stature Syndrome, Neonatal Marfan<br>Syndrome, Shprintzen-Goldberg Syndrome  | AD        | 100            | 2836 of<br>2845    |
| FBN2              | Congenital Contractural Arachnodactyly  | AD        | 100            | 115 of<br>115      |
| FKBP14            | Ehlers-Danlos Syndrome With Progressive Kyphoscoliosis, Myopathy, and Hearing Loss  | AR        | 99.98          | 7 of 8             |
| FLNA              | Cardiac Valvular Dysplasia, X-linked, Frontometaphyseal Dysplasia,<br>Melnick-Needles Syndrome, Otopalatodigital Syndrome Type I and Type<br>II, Melnick-Needles Syndrome, X-linked Ehlers-Danlos Syndrome  | X,XR,XD,G | 100            | NA of NA           |
| FLNB              | Atelosteogenesis, Type I, Atelosteogenesis Type III, Boomerang Dysplasia,<br>Larsen Syndrome, Spondylocarpotarsal Synostosis Syndrome   | AD,AR     | 100            | 124 of<br>124      |
| GGCX              | Pseudoxanthoma Elasticum-Like Disorder With Multiple Coagulation<br>Factor Deficiency, Combined Deficiency Of Vitamin K-Dependent Clotting<br>Factors   | AR        | 100            | 62 of 62           |
| GORAB             | Geroderma Osteodysplastica  | AR        | 96             | 17 of 18           |
| LOX               | Familial Thoracic Aortic Aneurysm And Aortic Dissection   | AD        | 95.47          | 8 of 8             |
| LTBP4             | Autosomal Recessive Cutis Laxa Type Ic, Duchenne Muscular Dystrophy   | AR        | 97.45          | 27 of 27           |
| LZTS1<br>MYLK     | Ehlers-Danlos Syndrome<br>Familial Thoracic Aortic Aneurysm And Aortic Dissection   | AD        | 99.73<br>99.95 | 6 of 6<br>50 of 50 |
|                   |   |           |                | 178 of             |
| NOTCH1            | Adams-Oliver Syndrome, Familial Bicuspid Aortic Valve   | AD        | 99.83          | 179                |
| P3H1              | Osteogenesis Imperfecta Type VIII   | AR        | 94.6           | NA of NA           |
| PIEZO2            | Distal Arthrogryposis Type 5 With Impaired Proprioception And Touch,<br>Gordon Syndrome, Marden-Walker Syndrome   | AD,AR     | 96.93          | 37 of 37           |
| PLOD1             | Ehlers-Danlos Syndrome Type V   | AR        | 100            | 36 of 36           |
| PLP1              | Pelizaeus-Merzbacher Disease, Spastic Paraplegia Type 2   | X,XR,G    | 100            | NA of NA           |
| PRDM5             | Brittle Cornea Syndrome   | AR        | 99.86          | 13 of 13           |
| PYCR1             | Autosomal Recessive Cutis Laxa Type IIb, Type IIIb, Geroderma<br>Osteodysplastica   | AR        | 100            | 44 of 44           |
| RIN2              | Macrocephaly, Alopecia, Cutis Laxa, And Scoliosis, Rin2 Syndrome  | AR        | 99.6           | 4 of 4             |
| ROBO3             | Horizontal Gaze Palsy With Progressive Scoliosis  | AR        | 99.88          | 45 of 45           |
| SKI<br>SLC39A13   | Shprintzen-Goldberg Craniosynostosis Syndrome<br>Slc39a13-Related Spondylodysplastic Ehlers-Danlos Syndrome   | AD<br>AR  | 99.66<br>100   | 39 of 39<br>9 of 9 |
| SIC39A13<br>SMAD2 | Buschke-Ollendroff Syndrome, Osteopoikilosis  | -         | 100            | 9 of 9<br>19 of 19 |
| SAINDL            | Subtrine offention synarolite, Osteopoikilosis  |           | 100            | 13 01 13           |

| SMAD3    | Loeys-Dietz Syndrome Type 3, Aneurysm-Osteoarthritis Syndrome,<br>Familial Thoracic Aortic Aneurysm And Aortic Dissection      | AD    | 100   | 128 of<br>128 |
|----------|--|-------|-------|---------------|
| SPARC    | Osteogenesis Imperfecta Type XVII  | AR    | 100   | 4 of 4        |
| TGFB2    | Loeys-Dietz Syndrome Type 4, Familial Thoracic Aortic Aneurysm And<br>Aortic Dissection  | AD    | 99.9  | 41 of 44      |
| TGFB3    | Loeys-dietz Syndrome 5; Lds5 , Familial Thoracic Aortic Aneurysm And Aortic Dissection   | AD    | 100   | 34 of 35      |
| TGFBR1   | Loeys-Dietz Syndrome, Type 1a Loeys-Dietz Aortic Aneurysm Syndrome,<br>Familial Thoracic Aortic Aneurysm And Aortic Dissection | AD    | 94    | 96 of<br>100  |
| TGFBR2   | Loeys-Dietz Syndrome Type 1b, Familial Thoracic Aortic Aneurysm And<br>Aortic Dissection                                       | AD    | 99.9  | 165 of<br>166 |
| TNFRSF1A | Tumor Necrosis Factor Receptor 1 Associated Periodic Syndrome  | AD    | 95.77 | 111 of<br>112 |
| TNXB     | Classical-like Ehlers-Danlos Syndrome Type 1   | AD,AR | 92.75 | 29 of 33      |
| ZNF469   | Brittle Cornea Syndrome  | AR    | 99.91 | 79 of 79      |

\*Inheritance: AD: Autosomal Dominant; AR: Autosomal Recessive; X: X linked; XLR: X linked Recessive; Mi: Mitochondrial; Mu: Multifactorial. \*\*Number of clinically relevant mutations according to HGMD

# Methodology



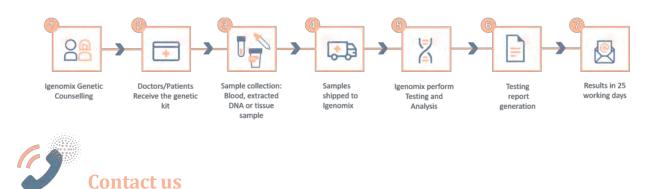

Call +34 963 905 310 or send an email to <u>supportspain@igenomix.com</u> for any of the following objectives:

- Get more information about the test.
- Request your kit.
- Request a pick up of the kit after collecting the sample.

#### References

- 1. Scheper MC, Nicholson LL, Adams RD, Tofts L, Pacey V. The natural history of children with joint hypermobility syndrome and Ehlers-Danlos hypermobility type: a longitudinal cohort study. *Rheumatology (Oxford)*.
- Malfait, F., Wenstrup, R. J., & De Paepe, A. (2010). Clinical and genetic aspects of Ehlers-Danlos syndrome, classic type. Genetics in medicine: official journal of the American College of Medical Genetics, 12(10), 597–605. <u>https://doi.org/10.1097/GIM.0b013e3181eed412</u>
- Malfait, F., Francomano, C., Byers, P., Belmont, J., Berglund, B., Black, J., Bloom, L., Bowen, J. M., Brady, A. F., Burrows, N. P., Castori, M., Cohen, H., Colombi, M., Demirdas, S., De Backer, J., De Paepe, A., Fournel-Gigleux, S., Frank, M., Ghali, N., Giunta, C., ... Tinkle, B. (2017). The 2017 international classification of the Ehlers-Danlos syndromes. *American journal of medical genetics. Part C, Seminars in medical genetics*, 175(1), 8–26. <u>https://doi.org/10.1002/ajmg.c.31552</u>
- 4. De Paepe, A., & Malfait, F. (2012). The Ehlers-Danlos syndrome, a disorder with many faces. *Clinical genetics*, 82(1), 1–11. https://doi.org/10.1111/j.1399-0004.2012.01858.x
- Ritelli, M., & Colombi, M. (2020). Molecular Genetics and Pathogenesis of Ehlers-Danlos Syndrome and Related Connective Tissue Disorders. Genes, 11(5), 547. <u>https://doi.org/10.3390/genes11050547</u>
- Miller, E., & Grosel, J. M. (2020). A review of Ehlers-Danlos syndrome. JAAPA : official journal of the American Academy of Physician Assistants, 33(4), 23–28. https://doi.org/10.1097/01.JAA.0000657160.48246.91